# Diagnosis and Clinical Management of Canine Monocytic Ehrlichiosis in a Non-descriptive Breed of Dog – A Case Report



By:

Md. Moktadir Billah Reza

Roll No: 13/42; Reg No: 00971

Intern ID: 40

A clinical report submitted in partial satisfaction of the requirements for the degree of

**Doctor of Veterinary Medicine** 

Faculty of Veterinary Medicine

Chittagong Veterinary and Animal Sciences University Khulshi-4225, Chittagong, Bangladesh

# Diagnosis and Clinical Management of Canine Monocytic Ehrlichiosis in a Non-descriptive Breed of Dog – A Case Report



Approved by:

.....

## Professor Dr. Mohammad Belayet Hossain

Department of Physiology, Biochemistry and pharmacology
Faculty of Veterinary Medicine

Chittagong Veterinary and Animal Sciences University
Khulshi, Chittagong- 4225, Bangladesh.
September, 2018.

## **Table of contents**

Contents	Page
List of tables	I
List of figures	I
List of abbreviations	II
Abstract	III
Chapter 1: Introduction	1
Chapter 2: Case history, clinical observations and diagnosis	2
Chapter 3: Result and treatments	5
Chapter 4: Discussion	6-7
Conclusion	8
References	9-12
Acknowledgement	13
Biography	14

### List of tables

Table	Title	Page
1 1	d post- treatment in dog suffering from	3
	gical parameters of the dog infected by	3

### List of figures

Figure	Title	Page
Figure 01:	The infected dog with of several cutaneous echymoses (arrow)	4
Figure 02:	Whole blood transfusion to Canine Monocytic Ehrlichiosis affected dog	4
Figure 03:	Showing the presence of intracytoplasmic morula of	
	Ehrlichia canis (arrow) in monocyte (Giemsa, 100x)	4

### List of abbreviations

Abbreviations	Elaborations
UVH	University Veterinary Hospital
mg/kg	Milligram per kg
IV	Intravenous
PO	Per Oral
IM	Intra-muscular
SQ	Sub-cutaneous
SID	Single in Day
BID	Bis in die (Use twice a day)
BW	Body Weight
bpm	Beats per minute
PCT	Procalcitonin
ICU	Intensive Care Unit

#### **ABSTRACT**

Canine monocytic ehrlichiosis (CME) is one of the most common tick borne disease among dog population in Selangor, Malaysia as well as tropical, sub-tropical region in Asia and is caused by Ehrlichia canis. The present study was conducted at the University Veterinary Hospital, Faculty of Veterinary Medicine, University of Putra Malaysia, Selangor, Malaysia. The study was carried out on dog was presented to UVH, Selangor, Malaysia, for treatment with a history of anorexia, fever, tick infestation, weakness, anemia, scanty feces, bloody urine, swollen of prefemoral, prescapular, submandibular and popliteal lymphnodes, shrunken eye ball with reddish pupil and reluctant to walk. Blood samples were collected to analyze hematological parameters where anemia, thrombocytopenia and low PCV (10%) were found. Confirmative diagnosis was done by peripheral blood smear examination for presence of intracytoplasmic morula of (E.Canis) within monocytes. On the day of hospitalization the dog was treated with Enrofloxacin @ 5 mg/kg IV, SID for 10 days with intravenous 0.9% NaCl saline (250 ml/day), Ranitidine@ 2 mg/kg IV BID for 5 days, Vitamin K @2.5mg/kg SQ in multiple sites BID for 5 days, Doxycycline tablet @ 10 mg /kg, PO after food SID for 10 days, Meloxicam @2.5mg/kg BW IM SID and 450 ml whole blood transfusion also performed at 3<sup>rd</sup> day of hospitalization. The infected dogs showed remarkable improvement in hemorrhagic tendency after whole blood transfusion and complete recovery after 10 days of therapy with doxycycline and enrofloxacin.

**Keywords:** Canine monocytic ehrlichiosis, *Ehrlichia canis*, Doxycycline, Enrofloxacin, Blood transfusion

#### INTRODUCTION

Ehrlichiosis in canines also known as canine rickettsiosis, canine hemorrhagic fever, canine typhus, tracker dog disease, and tropical canine pancytopenia, is caused by rickettsial microorganism Ehrlichia canis, which is small pleomorphic gram negative coccoid bacteria belonging to family Ehrlichiaceae. The brown dog tick, Rhipicephalus sanguineus is the main vector which harbours Ehrlichia organism and transmits it to dogs (Melo et al., 2011; Mylonakis et al., 2004; Davoust et al., 2005). Ehrlichia canis is distributed worldwide in dog population and wild canids (Harrus et al., 1996; Dagnone et al., 2003). This microorganism enters the blood circulation by bite of brown dog ticks and parasitizes the monocytes and multiply intracellularly forming a mulberry-like structure called morula which is diagnostic feature for canine ehrlichiosis. Ehrlichiosis is a multisystemic disorder which may produce hemorrhage tendency, lymphadenopahty, splenomegaly, hepatomegaly, along with cardiac/renal disorders and myelosupression (Aysul et al., 2012). The disease was first described in 1935 in Algeria, as a febrile sickness associated with leukopenia, thrombocytopenia, depression and anemia in several dogs (Donatien et al., 1935). Some including Ehrlichia closely related pathogens, ewingii, Ehrlichia chaffeensis, Anaplasma phagocytophilum and Neorickettsia risticii, are shown to cause similar clinical and hematological manifestations in dogs as well ( Dumler et al., 2001; Dawson et al., 1991). However, E. canis is responsible for the most common and clinically severe form of canine ehrlichiosis, and may also be a cause of human ehrlichiosis (Perez et al., 1996, 2006). Canine monocytic ehrlichiosis mainly seen in three forms. Acute form followed by subclinical and chronic forms. Disease is mainly characterized by fever, anorexia, weakness, epistaxis, lymphadenopathy, tick infestation, and ocular changes (Hernandez et al., 2012). In E. canis infections the significant hemopathological findings were determined in dogs with acute (thrombocytosis), subclinical and chronic (anemia, thrombocytopenia, leukopenia) (Waner et al., 1999). The aim of the present case study was to present the Canine monocytic ehrlichiosis (CME) and it's diagnosis, clinical management also discuss the results with already known veterinary literature.

#### CASE HISTORY, CLINICAL OBSERVATIONS AND DIAGNOSIS

An eight years old, female, local non descriptive dog (13.6 kg BW) was presented at the University Veterinary Hospital, Faculty of Veterinary Medicine, University of Putra Malaysia, Selangor, Malaysia. It was having history of anorexia, fever, tick infestation, weakness, anemia, scanty feces, bloody urine, swollen of prefemoral, prescapular, submandibular and popliteal lymphnodes, shrunken eye ball with reddish pupil and reluctant to walk which might be due to pain in the joints. Clinical examination of the dog revealed rise in body temperature (104.8°F), tachyponea (48/min), tachycardia (146bpm) (Table 1), several cutaneous echymoses (Figure 01) and dullness. On physical inspection capillary refill time (CRT) increased to 3 seconds, conjunctival mucous membrane was pale, second degree of dehydration and on palpation splenomegaly and partial hepatomegaly observed which was similar to Parmar et al., 2013. Blood was collected and subjected to routine haematology and biochemistry. Peripheral blood and whole blood with EDTA was collected for laboratory examination. Peripheral blood smear was made from the animal and subjected to direct microscopic examination using Giemsa stain for hemoprotozoan parasite investigation. Diagnosis was based on presence of intracytoplasmic morulae in monocyte on peripheral blood smear examination which confirmed the presence of ehrlichia infection (Figure 03).

Hematology revealed Anaemia (Hb-2.70 g/dl), RBC'S ( $1.27\times10^{12}$ / L), Packed Cell Volume (10%), Plasma Protein (50 g/L) Thrombocytopenia (Platelet count- 3 thousand/mm<sup>3</sup>), Neutrophil ( $24.92\times10^{9}$ /L), Lymphocytes ( $6.47\times10^{9}$ /L), Monocytes ( $5.64\times10^{9}$ /L) and PCT (0.00%) (**Table 2**)

Thus on the basis of laboratory and clinical examination ehrlichiosis was confirmed. Similar findings were also observed by Waner *et al.*, 1999.

Table 1: Vital parameters pre and post- treatment in dog suffering from Ehrlichiosis

Parameters	Pre-treatment	Post-treatment
Temperature (°F)	104.8	101.6
Respiration rate (/min)	48	28
Heart rate (bpm)	146	90

Table 2. Values of the hematological parameters of the dog infected by Ehrlichiosis

Parameters	Pre-treatment	Reference value	Post-treatment
Hemoglobin (g/dl)	2.7	12.0 – 18.0	13.9
RBC (10 <sup>12</sup> /L)	1.27	5.65 – 8.87	5.8
PCV (%)	10	37 - 57	39
Plasma Protein (g/L)	50	57 - 71	62
Thrombocyte (thou/mm <sup>3</sup> )	3	160 - 510	178
Neutrophil (10 <sup>9</sup> /L)	24.92	3.0-12.5	10.56
Lymphocytes (10 <sup>9</sup> /L)	6.47	1.0-4.0	2.4
Monocytes (10 <sup>9</sup> /L)	5.64	0.16- 1.12	0.85
PCT (%)	0.00	0.14 - 0.46	0.23

#### **FIGURES**

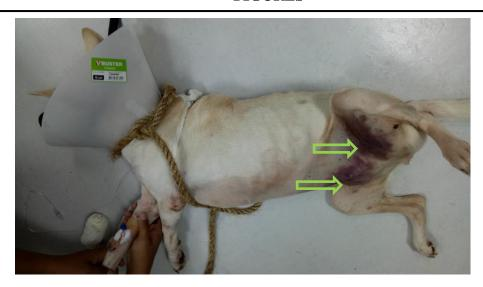

Figure 01: The infected dog with of several cutaneous echymoses (arrow).

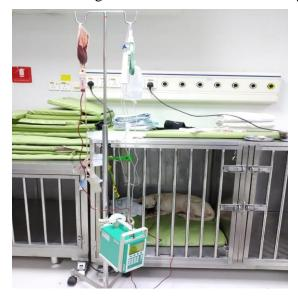

Figure 02: Whole blood transfusion to Canine Monocytic Ehrlichiosis affected dog.

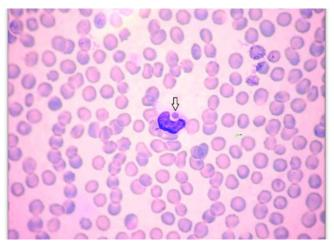

**Figure 03**: Showing the presence of intracytoplasmic morula of *Ehrlichia canis* (arrow) in monocyte (Giemsa, 100x)

#### **RESULTS AND TREATMENTS**

Based on clinical signs, hematological and biochemical reports the case was suspected for hemaprotozoan infection and blood smear confirmed it as E. canis infection because the presence of intracytoplasmic morulae in monocytes in peripheral blood smear. On the day of presentation to University Veterinary Hospital the dog was placed into small animal ICU unit for close monitoring and treated with Enrofloxacin (Baytril from Bayer Animal Health Ltd., Malaysia) @ 5 mg/kg IV, SID for 10 days along with intravenous 0.9% NaCl saline (250 ml/day where 50 ml /hour), Ranitidine@ 2 mg/kg IV BID for 5 days as a H2 Blocker, Vitamin K @2.5mg/kg SQ in multiple sites BID for 5 days as blood coagulation factor, Doxycycline tablet @ 10 mg /kg, PO after food, SID for 10 days, Meloxicam @2.5mg/kg BW IM SID as a antipyretic drug. Due to severe anemia and low PCV (10%), total 450 ml blood transfusion (108.8 ml / hour) was performed for this dog on 3<sup>rd</sup> day of hospitalization (Figure 2). The blood was collected from a 27.8 kg weighted shelter donor male dog and its PCV, Plasma Protien was 47% and 84.9 g/L respectively. On day 10 of the treatment, vital parameters were normal (**Table 2**), parasitemia was reduced significantly with clinical and hematological improvement. After 10 days of treatment dog recovered successfully.

#### **DISCUSSION**

Treatment of Ehrlichia canis infections is considered to be successful when dogs recover clinically, the hematology and biochemistry values return to normal and the organism can no longer be shown to be present in the body. There are numerous anecdotal reports of the efficacy of antimicrobials in the treatment of E. canis infections. Drugs reported to be effective against E. canis include doxycycline (Brouqui et al., 1990; Kontos et al., 1998), short and long-acting oxytetracycline (Brouqui et al., 1990, 1991), imidocarb dipropionate (Adenyanju et al., 1982), enrofloxacin (Neer et al., 1999; Brietschwerdt et al., 1991; Kontos et al., 1998). Antibiotics reported to be ineffective against E. canis include penicillin G (Breitschwerdt et al., 1987), erythromycin (Brouqui et al., 1991) and chloramphenicol (Bartsch et al., 1996; Brietschwerdt et al., 1991). In general, the significance of these reports is difficult to interpret, as in many cases they were based only on clinical improvement of dogs following treatment, and in some cases the disappearance of E. canis morulae from blood smears. These changes also occur, however, in dogs that remain infected and progress from the acute to the subclinical phase of the disease. There are now a number of more controlled studies on the efficacy of enrofloxacin in the treatment of experimentally and naturally-acquired E.

In this study we used as same dose of enrofloxacin which is suggested by Kontos and Athanasiou.,(1998) and therapeutic dose of doxycycline was similar with Barman *et al.*, 2014; Kottadamane *et al.*, 2016; Harrus *et al.*, 2004. The efficacy of enrofloxacin against *E. canis* is supported by the results of *in vitro* studies, where doxycycline was found to have a rickettsiocidal effect on the organism (Kontos et al., 1998). Our findings were concurrent with Dushyant et al., 2015 who reported that whole blood transfusion improves the erythrocyte count, PCV and platelets and reduction in monocyte and neutrophils was recorded after few days of therapy which can be explained by antimicrobial doxycycline clearing up the infection of *E. canis*. Harrus *et al.*, 2004 reported that most dogs recover from acute and subclinical

canis infections.

disease when treated with appropriate and adequate dosages of doxycycline or other tetracyclines which are the first line of drugs for ehrlichiosis.

The dogs recovered completely and found to be negative for ehrlichiosis 10 days post therapy by blood smear examination and also hematol-biochemical parameters were in the normal range of species.

#### **CONCLUSION**

The animals showed substantial improvement in condition after 2-3 days, started taking food. Doxycycline is the drug of choice for canine ehrlichiosis where enrofloxacin combination will enhance the recovery and whole blood transfusion can be adopted as a supportive therapy for severely anemic and thrombocytopenic cases. The clinical recovery can be observed within 2-3 day of therapy and regimen needs to be continued for 10-15 days for clearing up parasitemia.

#### REFERENCES

- Adenyanju BJ, Aliu YO.1982. Chemotherapy of canine ehrlichiosis and babesiosis with imidocarb dipropionate. Journal of the American Hospital Association. 18:827-830.
- Aysul, N., Ural, K., Cetinkaya, H., Kuşkucu, M., Toros, G., Eren, H. and Durum, C. 2012. Doxycyclinechloroquine combination for the treatment of canine monocytic ehrlichiosis. Acta Scientiae Veterinariae. 40(2): 1031.
- Barman D, B. C. Baishya, D. Sarma, A. Phukan and T. C. Dutta. 2014. A case report of canine Ehrlichia infection in a Labrador Dog and its therapeutic management: Bangladesh Journal of Veterinary Medicine . 12 (2): 237-239
- Bartsch RC, Greene RT. 1996. Post-therapy antibody titers in dogs with ehrlichiosis: follow-up study on 68 patients treated primarily with tetracycline and/or doxycycline. Journal of Veterinary Internal Medicine.; 10:271-274.
- Breitschwerdt EB, Woody BJ, Zerbe CA. 1987. Monoclonal gammopathy associated with naturally occurring canine ehrlichiosis. Journal of Internal Veterinary Medicine.; 1:2-9.
- Brietschwerdt EB, Davidson MG, Aucoin DP. 1991. Efficacy of chloramphenicol, enrofloxacin, and tetracycline for treatment of experimental Rocky Mountain spotted fever in dogs. Antimicrobial Agents Chemotherapy.;35:2375–2381.
- Brouqui P, Davoust B, Haddad S, Vidor E, Raoult D. 1991. Serological evaluation of Ehrlichia canis infections in military dogs in Africa and Reunion Island. Veterinary Microbiology.; 26:103-105.
- Brouqui P, Raoult D. 1990. *In vitro* susceptibility of Ehrlichia sennetsu to antibiotics. Antimicrobial Agents and Chemotherapy.; 34:1593-1596.

- Dagnone, A.S., De Morais, H.S.A., Vidotto, M.C., Jojima, F.S. and Vidotto, O. 2003. Ehrlichiosis in anemic, thrombocytopenic, or tick-infested dogs from a hospital population in South Brazil. Veterinary Parasitology, 117(4): 285-290.
- Davoust, B., Keundjian, A., Rous, V., Maurizi, L. and Parzy, D. 2005. Validation of chemoprevention of canine monocytic ehrlichiosis with doxycycline. Veterinary Microbiology, 107(3): 279-283.
- Dawson J, Anderson B, Fishbein D, Sanchez J, Goldsmith C. 1991. Isolation and characterization of an *Ehrlichia* sp. from a patient diagnosed with human ehrlichiosis. Journal of Clinical Microbiology, 29: 2741.
- Donatien A, Lestoquard F. 1935. Existence en Algerie d'une rickettsia du chien. Bull. Soc Pathol Exot, 28: 418–419.
- Dumler JS, Barbet AF, Bekker CP, Dasch GA, Palmer GH, Ray SC, Rikihisa Y, Rurangirwa FR. 2001. Reorganization of genera in the families Rickettsiaceae and Anaplasmataceae in the order Rickettsiales: unification of some species of Ehrlichia with Anaplasma, Cowdria with Ehrlichia and Ehrlichia with Neorickettsia, descriptions of six new species combinations and designation of Ehrlichia equi and 'HGE agent' as subjective synonyms of Ehrlichia phagocytophila. International Journal Systemic Evolution Microbiology. 51: 2145–65.
- Dushyant Kumar Sharma, V.K. Gupta, Surender Bansal, Vivek Joshi, R.S.K. Mandal, Mamta Singh and A.G. Bhanuprakash. 2015. Therapeutic efficacy of doxycycline with whole blood transfusion in management of thrombocytopenic ehrlichiosis in canines: International Journal of Advanced Research, Volume 3, Issue 7, 353-357
- Harrus, S., Kenny, M., Miara, L., Aizenberg, I., Waner, T. and Shaw, S. 2004. Comparison of simultaneous splenic sample PCR with blood sample PCR for diagnosis and treatment of experimental Ehrlichia canis infection. Antimicrob. Agents. Chemother., 48(11): 4488-4490
- Harrus, S., Waner, T., Avidar, Y., Bogin, E., Peh, H.C. and Bark, H. 1996.

  Serum protein alterations in canine ehrlichiosis. sVeterinary

  Parasitology, 66(3): 241-249

- Hernandez GV, Andre MR, Faria JLM, Munhoz TD, Rodriguez MH, Machado RZ. 2012. Molecular and serological detection of *Ehrlichia canis* and *Babesia vogeli* in dogs in Columbia. Veteterinary Parasitology.; 186:254-260.
- Kontos VI, Athanasiou LV. 1998. Use of enrofloxacin in the treatment of acute canine ehrlichiosis. Canine Practice, 23:10–14
- Kottadamane M.R, Dhaliwal P.S and Singla L. 2016. Diagnosis and treatment of canine monocytic Ehrlichiosis in a Boxer breed of dog—A Case Report. International Journal of Science, Environment and Technology, Vol. 5, No 5, 2016, 3099 3105
- Melo, A.L., Martins, T.F., Horta, M.C., Moraes-Filho, J., Pacheco, R.C., Labruna, M.B. and Aguiar, D.M. 2011. Seroprevalence and risk factors to Ehrlichia spp. and Rickettsia spp. in dogs from the Pantanal Region of Mato Grosso State, Brazil. Ticks Borne Diseases, 2(4): 213-218.
- Mylonakis, M.E., Koutinas, A.F., Breitschwerdt, E.B., Hegarty, B.C., Billinis, C.D., Leontides, L.S. and Kontos, V.S. 2004. Chronic canine ehrlichiosis (*Ehrlichia canis*): a retrospective study of 19 natural cases. Journal of the American Animal Hospital Association, 40(3): 174-184
- Neer T. M., Susan M. Eddlestone, Stephen D. Gaunt, Richard E. Corstvet. 1999. Efficacy of Enrofloxacin for the Treatment of Experimentally Induced *Ehrlichia canis* Infection. Journal of Veterinary Internal Medicine.;13:501–504
- Parmar C, Pednekar R, Jayraw A and Gatne M. 2013. Comparative diagnostic methods for canine ehrlichiosis. Turkish Journal of Veterinary and Animal Sciences, 37: 282-290.
- Perez M, Bodor M, Zhang C, Xiong Q, Rikihisa Y. 2006. Human infection with *Ehrlichia canis* accompanied by clinical signs in Venezuela. Annals of the New York Academy of Sciences, 1078: 110–117.

- Perez M, Rikihisa Y, Wen B. 1996. *Ehrlichia canis*-like agent isolated from a man in Venezuela: antigenic and genetic characterization. Journal of Clinical Microbiology, 34: 2133–2139.
- Waner, T., Keysary, A., Bark, H., Sharabani, E. and Harrus, S. 1999. Canine Monocytic Ehrlichiosis—An Overview. Israel Journal of Veterinary Medicine, 54, 103-107.

#### **ACKNOWLEDGEMENT**

The author is ever grateful and indebted to the Almighty ALLAH without whose grace it would have never been possible to pursue this study in this field of science and to complete this Clinical report writing for the Degree of Doctor of Veterinary Medicine (DVM).

The author would like to thanks his reverend and beloved teacher and supervisor Professor Dr. Mohammad Belayet Hossain, Dept. of Physiology, Biochemistry and Pharmacology ,Chittagong Veterinary and Animal Sciences University for his valuable advice, suggestions and kind co-operation during the study period.

The author expresses his sincere gratitude and gratefulness to Dr. Noor Alimah, Head of the Small Animal ICU Unit, University Veterinary Hospital, and University of Putra Malaysia for his valuable advice, inspiration, and cordial cooperation, valuable suggestion during the study period and internship period at University of Putra Malaysia.

The author would like to express his heart felt appreciation & thanks to the staff of University Veterinary Hospital, University of Putra Malaysia, especially the director who support in ups and downs, as well as dog-owner of his valuable cooperation.

#### **BIOGRAPHY**

I am Md. Moktadir Billah Reza from Naogaon, Bangladesh. I have completed my Secondary School Certificate (SSC) examination in 2010 with GPA-5 from K.D Govt. High School, Naogaon Sadar, Naogaon and Higher Secondary Certificate (HSC) examination in 2012 with GPA 5.00 from Bogra Cantonment Public School & Collage, Bogra. Currently I have been doing my internship programme which is the compulsory of DVM programme under the Faculty of Veterinary Medicine, Chittagong Veterinary and Animal Sciences University. I have finished my clinical training at Tamil Nadu Veterinary & Animal Sciences University, India and University of Putra Malaysia, Malaysia for one month at each university. My favorite hobby is making people happy. My research interest is molecular epidemiology of zoonotic diseases and one health. I feel much interest in exploring & spreading new techniques for contributing in development of veterinary field in Bangladesh.